





# Hesperidine promotes recovery of ulcerative colitis and inhibit inflammatory responses in acetic acid-treated rat Abd-elrahman N.M., Farid, A.S. and Fararh, K.M

Clinical Pathology Dept., Faculty of Veterinary Medicine, Benha University.

ABSTRACT

The present study was designed to investigate the protective effect of hesperidin extract on some blood and biochemical profile in addition interleukin-1 (IL-1) and zonula occluding -1(ZO-1) gene expression of colon tissue in acetic acid-induced ulcerative colitis in rats. Forty rats were divided into four equal groups. Group I (c) group (control normal group) was received no drugs. Group II (AA) group (Acetic acid induced colitis group) rats were administrated with 2 ml of acetic acid (AA) 4% intracolonic as a single dose. Group III (HMC) group (Hesperidin methyl chalone group) rats were administrated hesperidin orally (200 mg/kg, b.wt/day) for 14 days. Group IV (HMC+AA) group (Hesperidin protected + acetic acid 4% induce colitis group) rats were administrated orally (200 mg/kg, b.wt/day) for 14 days and at the 11th day were administrated intracolonic with 2 ml AA 4% as a single dose. The obtained results showed that significant decrease in neutrophils to lymphocytes ratio (N/LR) and increase in lymphocytes to monocytes ratio (L/MR) in (HMC+AA) group when compared with (AA) group. In addition, ALP in serum was significantly decrease with significant down-regulation in IL-1ß, inducible nitric oxide (iNOS), cyclooxygenase-2 (COX2) and ZO-1 gene expression level in colon tissue of (HMC+AA) group when compared with (AA) group. The results revealed that hesperidin has protective, anti-inflammatory and antioxidant effects in experimental model of ulcerative colitis induced in rats.

**Keywords:** *IL-1* $\beta$ , *ZO-1*, *hesperidin*, *acetic acid*, *rats*.

(http://www.bvmj.bu.edu.eg) **BVMJ-36(1): 133-146, 2019**)

### 1. INTRODUCTION

(IBD) Inflammatory bowel disease comprises a group of chronic relapsing disorder characterized by inflammation of the gastrointestinal tract, which includes Crohn's disease (CD) and ulcerative colitis (Uc) (Khor et al., 2011). Although the exact cause of IBD is still not clear, but two broad hypotheses have arisen regarding the fundamental nature of the pathogenesis of IBDs. The first contends that primary deregulation of the mucosal immune system leads to excessive immunologic responses to normal microbiota (Stecher and Hardt,

2008). The second one is abnormal gastrointestinal (GI) tract luminal factors such as microorganisms of GI tracts, oxidative stress, and defects in the GI mucosal barrier which allow the penetration of luminal factors into mucosa (Rahimi etal., 2010).

UC occurs in the inner lining of the colon (large intestine) or rectum and the common symptoms are diarrhea, abdominal cramps and rectal bleeding (*Debnath et al., 2012*). Furthermore, ulcerative colitis is characterized by significant thickening and dense infiltration of neutrophils,

monocytes, macrophages and T cells typically on the mucosal layer of the bowel wall (*Ellrichmann et al.*, 2014).

The intestinal epithelium is a first line of defense against luminal bacteria, which consists of absorptive and secretory cells such as goblet cells and small intestinal Paneth cells (Beisner et al., 2010). The integrity of layer is maintained by several proteins which include tight junctions (TJs), adherens junctions and desmosomes. It does not only provide mechanical barrier but also release number of microbe-killing molecules (Beisner et al., 2010). Acetic acid-induced colitis is a model used to screen various drugs for colitis (Mohsen et al., 2011).

Hesperidin is a flavanone-type flavonoid that can be found in abundance in citrus fruits (oranges and lemons). It has natural anti-oxidative and anti-inflammatory effects (*Parhiz et al.*, 2015). Consequently, the aim of the present study was to investigate the protective effects, an anti-inflammatory, and antioxidant properties of hesperidin extracts against acetic acid induce UC in rats *via* determinations of the levels of IL-1B, IL-10, iNOS, COX-2, and ZO-1.

### 2. MATERIALS AND METHODS

### 2.1. Experimental animal:

The present study was carried out on forty (40) Wistar rats of 6 weeks age, weighing

All animals were caged and maintained on a standard diet, with free access to tap water and were acclimatized for 1 week before the starting of the experiment.

### 2.2. Acetic acid solution (4% v/v):

The acetic acid 4% was prepared by diluting glacial acetic acid 99.9% with 0.9 physiological saline.

*Induction of colitis:* 

Experimental ulceration in colon tissue was done according to the method described by *Mousavizadeh et al.*, (2009) with slight modification. In brief, under light ether anesthesia rats were administered 2 mL of 4% acetic acid solution (v/v) intracolonic using polyurethane tube (external diameter 2mm). After AA administration, rats were hold horizontally for 2 min to prevent AA leakage from anal opening. Control animals underwent the same procedure using equal volume of normal saline instead of AA solution.

### 2.3. Hesperidin Methyl Chalcone:

Hesperidin was purchased from I Herb Company, USA, Hesperidin was dissolved in distilled water and administrated orally once daily at a dose of 200 mg/kg body weight (*Acipayam et al., 2013*) by gastric tube for 10 days before intracolonic injection with acetic acid and for 4 days after intracolonic injection with acetic acid.

100-120 g obtained from the Animal House, Faculty of Veterinary Medicine, Benha University, Egypt. 2.4. Experimental design:

groups	Chemical /Route/ Dose/Duration	Type and Time of sampling / Parameters measured
C	Saline given intracolonic at a dose of 2ml as single dose.	
AA	Acetic acid 4% given <i>via</i> intracolonic route at a dose of 2 /ml as a single dose.	Whole blood, Serum and tissues samples of colon at 2, 4 day of intracolonic
НМС	Hesperidin Methyl Chalcone given <i>via</i> intragastric route at a dose of 200mg/kg B.W once daily by gastric tube for 14 days.	injection with diluted acetic acid4% for:  - Total leukocytic count and differential leukocytic count.  - Biochemical studies:     Measurement of total protein, albumin, ALP in serum.  - Determination of mRNA expression of inflammatory cytokines: IL-1ß, IL-10, ZO-1 COX-2 and iNOs in tissue.  - Histopathological examination:     Colonic segments were stained by H&E.
HMC+AA	Hesperidin Methyl Chalcone given <i>via</i> intragastric route at a dose of 200mg/kg B.W once daily by gastric tube for 14 days. On 11th day of experimental period administrated with 2 ml of acetic acid 4% intracolonic as a single dose.	

# 2.5. Determination of Total proteins: *Principle*:

Serum total proteins were determined according to Biuret method of *Vassault et al.*, (1986). In this method, copper ions in alkaline media react with peptide bonds of proteins producing violet color, which is proportional to the amount of protein present in the serum sample when measured colorimetrically at 550 nm.

### 2.6. Determination of Albumin:

### Principle:

Colorimetric determination of albumin was performed according to the method of *Doumas*, (1971). At a pH (4.1), albumin binds with bromocresol green (BCG) to form blue -green complex. The color intensity of the blue - green color is directly proportional to the albumin concentration in the sample. It is determined by monitoring the increase in absorbance at 583 nm.

# 2.7. Determination of serum alkaline phosphatase activity (ALP):

### Principle:

Kinetic determination of ALP activity was performed according to the method of *Tietz*, (1983). Alkaline phosphate in the sample catalyzes the hydrolysis of colorless *p*-nitrophenyl phosphate (*p*-NPP) to give *p*-nitrophenol and inorganic phosphate. Optimized concentrations of zinc and magnesium ions are present to activate the

alkaline phosphatase in the sample. The *p*-nitrophenol released is directly proportional to the catalytic ALP activity. It is determined by measuring the increase in absorbance at 409 nm.

## 2.8. Real-time polymerase Chain Reaction (PCR) protocol:

Total RNA was extracted from colon tissues using RNeasy Mini kit (Qiagen,CA, USA) and the purity of obtained RNA was verified spectrophotometrically at 260/280 nm. Equal amounts of RNA (2 mg) were reverse transcribed into cDNA using Superscript Choice systems (Life Technolgies, USA) according the manufacturer's to instructions. To assess the expression of inflammation and apoptosis-associated target genes, quantitative realtime PCR was performed using SYBR green PCR Master mix (Applied Biosystems, CA, USA) as described by the manufacturer. Briefly, in a 25 ml reaction volume, 5 ml of cDNA was added to 12.5 ml of 26SYBR green Master mix and 200 ng of each primer. PCR reactions included 10 min at 95uC for activation of AmpliTaq Gold DNA polymerase, followed by 40 cycles at 95uC for 15 sec (denaturing) and 60uC for 1 min (annealing/extension). The expression level was calculated from the PCR cycle number (CT) where the increased fluorescence curve passes across a threshold value. The relative expression of target genes was obtained using comparative CT (DDCT) method. The DCT was calculated by subtracting GAPDH CT from that of target gene whereas DDCT was obtained by subtracting the DCT of calibrator sample (control gp) from that of test sample. The relative expression was calculated from the 2-DDCT formula (Livak and Schmittgen, 2001).

### 2.9. Histopathological examination:

Specimens were taken from the colon of rats and fixed in neutral buffered formalin saline (10%) for twenty four hour. Washing was done in tap water then ascending grades of ethyl alcohol were used for dehydration. Specimens were cleared in xylene and embedded in paraffin at 56 degree in hot air oven. Paraffin bees wax tissue blocks were prepared for sectioning at microns by slidge microtome. The obtained tissue sections glass were collected slides. on deparaffinized and stained by hemotoxylin and eosin stains for histopathological examination (Banchroft et al., 1996).

### 2.10. Statistical analysis:

Statistical analysis was performed using the statistical software package for social science (SPSS) for Windows (Version 16.0; SPSS Inc., Chicago, IL). The significance of differences between the experimental groups was evaluated by one-way analysis of variance (ANOVA). If one-way ANOVA indicated a significant difference, then differences between individual groups were estimated using Duncan as a post hoc. Results are expressed as the mean  $\pm$  standard error of mean. A *P*-value of less than 0.05 was considered significant (*Kinnear and Gray*, 2006).

### 3. RESULTS

The results presented in (Table 1,2) showed that there were no significant changes in TLC, lymphocytes, eosinophil and basophil in acetic acid-treated group after 2 days when compared with control group. Meanwhile, significant increases in neutrophil and neutrophil/lymphocytes

ratio (N/LR) were obtained in acetic acidtreated group after 2 and 4 days when compared with control group. Also, a significant increase in monocytes was observed in acetic acid-treated group after 2 days, but a significant decrease in lymphocytes/monocytes ratio (L/MR) was observed in acetic acid-treated group after 2 and 4 days when compared with control group. Rats treated with acetic acid showed no significant changes in TLC, monocytes, eosinophil, and basophil after 4 days when compared with control group. Meanwhile, a significant decrease in lymphocytes was observed in acetic acid-treated group after 4 days when compared with control group. On the other hand, there was a significant increase in TLC of hesperidin protected plus acetic acid-treated group after 2 days when compared with acetic acid-treated group. Meanwhile, no significant change in TLC of hesperidin protected plus acetic acid-treated was observed after 4 days when compared with acetic acid-treated group. Also, no significant in eosinophil and basophil in hesperidin protected plus acetic acid-treated group was observed after 2 and 4 days when compared with acetic acidtreated group. Significant increases were obtained in lymphocytes and L/MR in hesperidin protected plus acetic acid-treated after 2 and 4 days, and there were

Our data in (table 3,4), concerning to biochemical parameters. alkaline (ALP) phosphatase results revealed significant elevations in acetic acid-treated group after 2 and 4 days when compared with control group. Meanwhile, total showed no protein (TP) significant alteration after 2 days, and TP showed significant decrease in acetic acid-treated group after 4 days when compared with control group. Additionally, significant decreases in albumin and albumin/globulin ratio (A/GR) was observed in acetic acidtreated group after 2 and 4 days, but a

decreases

monocytes, and N/LR after 2 and 4 days

when compared with acetic acid-treated

in

neutrophils,

significant

group.

significant increase in globulin in acetic acid-treated group after 2 and 4 days when compared with control group.

Regarding to, Hesperidin protected plus acetic acid treated rats showed significant reduction in ALP after 2 and 4 days when compared with acetic acid-treated group. Significant elevations were observed in TP, albumin, and A/GR in hesperidin protected plus acetic acid treated group after 2 and 4 days when compared with acetic acid-treated group. Meanwhile, there was a significant decrease in globulin of hesperidin protected plus acetic acid treated group after 2 days when compared with acetic acid-treated group and no significant change in globulin after 4 days when compared with acetic acid treated group.

The results present in fig. (1) concerning to cytokines changes, in acetic acid treated group showed significant increase in IL-1, INOs, COX-2, and ZO-1 after 4 days when compared with control group, while no significant change was observed in IL-10 in acetic acid-treated group after 4 days when compared with control group.

Conversely, hesperidin protected plus acetic acid-treated group showed significant decrease in IL-1, INOs, COX-2, and ZO-1 after 4 days when compared with acetic

acid-treated group, but IL-10 showed a nonsignificant change in hesperidin protected plus acetic acid-treated group after 4 days when compared with acetic acid-treated group.

Histopathological examination:

The middle part of colon of normal animal showed normal intestinal crypts with normal lining epithelium fig. (2). The middle part of the colon of rat that received acid after two davs administration degenerative showing changes in the epithelial cell lining of the villi fig. (3). Meanwhile after 4 days sever degenerative changes and desquamation of the epithelial cell that lining the intestinal villi were seen. Moreover heavy leukocytic infiltrations in the degenerated villi were also detected fig. (4). Middle part of the colon of the rat treated with hesperidin and acetic acid after 2 days from administration showing mild degenerative changes in the intestinal villi which manifested by mild desquamation of epithelial cell lining of this villi with mild intervillus leukocytic infiltration fig. (5). Meanwhile after 4 days the affected colon nearly showing normal histological structure except mild leukocytic infiltration around some of villi was detected fig. (6).

Table (1): Leukogram after 2 days in acetic acid treated (AA) group, hesperidin group (HMC), and hesperidin protected plus acetic acid group (HMC+AA).

Animals groups	WBCs (×10³/μl)	Neutrophils (×10³/µl)	Lymphocytes (×10³/µl)	Monocytes (×10³/µl)	N/L Ratio	L/M Ratio	Eosinophil (×10³/µl)	Basophil (×10³/µl)
C <sub>(D2)</sub>	9.33±0.32°	2.08±0.05°	$6.92\pm0.64^{cd}$	0.21±0.01°	$0.19\pm0.02^{b}$	$20.70\pm1.52^{bc}$	$0.29\pm0.01^{a}$	0.01±0.01a
$AA_{(D2)}$	$9.57\pm0.10^{c}$	$3.78\pm0.17^{a}$	$5.59\pm0.05^{d}$	$0.34\pm0.02^{a}$	$0.62\pm0.03^{a}$	$12.64\pm0.58^d$	$0.32\pm0.03^{a}$	$0.01\pm0.01^{a}$
$HMC_{(D2)}$	$11.17 \pm 0.05^{b}$	$2.28\pm0.01^{c}$	$7.35\pm0.03^{b}$	$0.21\pm0.01^{c}$	$0.21\pm0.02^{b}$	$19.55\pm1.31^{bc}$	$0.28{\pm}0.08^a$	$0.02\pm0.00^{a}$
HMC+AA <sub>(D2)</sub>	$12.85 \pm 0.44^a$	$2.85\pm0.04^{b}$	$8.82\pm0.37^{a}$	$0.24\pm0.01^{bc}$	$0.22\pm0.01^{b}$	$17.87 \pm 0.18^{c}$	$0.30{\pm}0.05^a$	$0.02 \pm 0.00^a$

Table (2): Leukogram after 4 days in acetic acid treated (AA) group, hesperidin group (HMC), and hesperidin protected plus acetic acid group (HMC+AA).

Animals groups	WBCs (×10³/μl)	Neutrophil s (×10³/μl)	Lymphocyte s (×10³/µl)	Monocytes (×10³/μ1)	N/L Ratio	L/M Ratio	Eosinophi 1 (×10³/µ1)	Basophil (×10³/µ1)
C <sub>(D4)</sub>	12.44±0.40 <sup>b</sup>	1.60±0.15°	7.21±0.10 <sup>b</sup>	0.49±0.03 <sup>a</sup>	0.17±0.01 <sup>d</sup>	23.90±0.66b	0.29±0.01	0.02±0.01
$AA_{(D4)}$	$12.65 \pm 0.46^{a}$	3.95±0.34 <sup>a</sup>	5.60±0.17°	0.52±0.01a	0.50±0.03a	18.71±0.01°	$0.32\pm0.01$	$0.02\pm0.01$
$HMC_{(D4)}$	$13.00\pm0.08^{a}$	2.07±0.06°	8.27±0.27 <sup>a</sup>	$0.42\pm0.01^{b}$	$0.22\pm0.01^{c}_{d}$	$21.97 \pm 0.14^{b}$	$0.27\pm0.01$	$0.02\pm0.01$
HMC+AA <sub>(D4)</sub>	13.54±0.11 <sup>a</sup>	2.85±0.01 <sup>b</sup>	8.81 ±0.06 <sup>a</sup>	$0.42\pm0.02^{b}$	0.29±0.02°	33.50±2.50 <sup>a</sup>	$0.34\pm0.01$	$0.02\pm0.00$

Mean values with different superscripts letters (a, b, c and d) within the same column are significantly different at (p<0.05). D<sub>2</sub> mean 2 days, D<sub>4</sub> mean 4 days.

AA :acetic acid treated group, HMC: hesperidin group, HMC+AA: plus acetic acid group

Table (3): Biochemical parameters after 2 days in acetic acid treated (AA) group, hesperidin group (HMC), and hesperidin protected plus acetic acid group (HMC+AA).

Animals groups	ALP (U/L)	Total Protein (g/dl)	Albumin (g/dl)	Globulin (g/dl)	A/G Ratio
C <sub>(D2)</sub>	482±12 <sup>b</sup>	6.01±0.32ab	4.35±0.01bc	1.55±0.05 <sup>d</sup>	2.25±0.04 <sup>b</sup>
$AA_{(D2)}$	$514\pm0.10^{a}$	$5.36\pm0.01^{b}$	$3.27\pm0.13^{d}$	$2.26\pm0.07^{a}$	1.71±0.26°
$HMC_{(D2)}$	382±5.10°	$6.67\pm0.03^{a}$	$5.00\pm0.03^{a}$	$1.70\pm0.03^{c}$	2.98±0.01a
HMC+AA <sub>(D2)</sub>	$469\pm0.15^{b}$	$6.61\pm0.35^{a}$	$4.40\pm0.04^{bc}$	1.76±0.01°	2.90±0.06a

Table (4): Biochemical parameters after 2 days in acetic acid treated (AA) group, hesperidin group (HMC), and hesperidin protected plus acetic acid group (HMC+AA).

Animals groups	ALP (U/L)	Total Protein (	g/dl)	Albumin (g/dl)	Globulin (g/dl)	A/G Ratio
C <sub>(D4)</sub>	410±23.50b	5.57±0.16 <sup>bc</sup>		4.14±0.21 <sup>a</sup>	1.17±0.11 <sup>c</sup>	$2.84\pm0.06^{bc}$
$AA_{(D4)}$	$460{\pm}8.05^{a}$	$4.28\pm0.53^{d}$		$3.50\pm0.09^{c}$	$1.90\pm0.09^{a}$	$2.22\pm0.09^{d}$
$HMC_{(D4)}$	$372\pm11.35^{bc}$	$6.80\pm0.01^{a}$		$4.60\pm0.12^{a}$	$1.64\pm0.05^{bc}$	$3.36\pm0.12^{a}$
$HMC+AA_{(D4)}$	$400 \pm 7.20^{bc}$	$5.73\pm0.30^{bc}$		$4.25{\pm}0.10^{ab}$	$1.68\pm0.02^{ab}$	$3.21 \pm 0.02^{ab}$

Mean values with different superscripts letters (a, b, c and d) within the same column are significantly different at (p<0.05).  $D_2$  mean 2 days,  $D_4$  mean 4 days.

AA :acetic acid treated group , HMC: hesperidin group, HMC+AA: plus acetic acid group

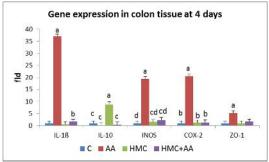

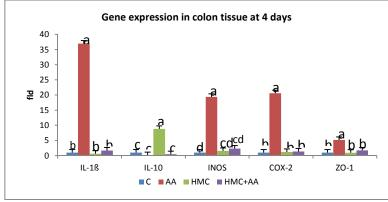

Figure (1): Changes in cytokines after 4 days of intracolonic injection with acetic acid in acetic acid (AA) group, Hesperidin (HMC) group, and hesperidin protected plus acetic acid (HMC+AA) group.

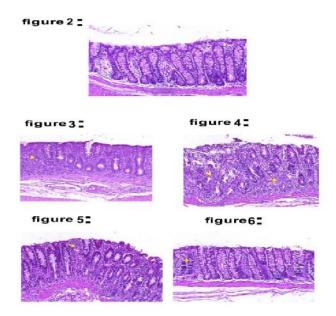

Figure 2-6: Figure 2. Middle colon of normal animal showing normal intestinal crypts with normal lining epithelium. Figure 3. Colon of animal traeted with acetic acid sacrificed at 2 days. Middle part of colon is showing colitis associated with crypt degenaration and necrosis of the most upper and heavy leukocytic infiltration (arrowhead). Figure 4. Middle colon of acetic acid-treated animal (sacrificed at 4 days) showing diffuse colitis. Figure 5. Animal treated with HMC +AA (sacrificed at 2 days) Middle colon is showing moderate degree of colitis (arrowhead indicates marked leukocytic infiltration between crypts). Figure 6. Animal treated with AA+HMC (sacrificed at 4 days) showing mild degree of colitis (arrow indicates area focal degenerated crypts), H&E, X200.

### 4. DISCUSSION

Concerning to acetic acid-treated group, were significant increases neutrophil and neutrophil/ lymphocytes ratio (N/LR) after 2 and 4 days when compared with control group. These results agree with Cherfane et al., (2015) who reported that Neutrophil/Lymphocyte ratio (NLR) has been generally observed in inflammatory disease such as ulcerative colitis. An increase in N/LR means systemic inflammation responses (Xue et 2014). Meanwhile, lymphocytes showed significant decrease in acetic acidtreated group after 4 days when compare with control. These results agree with Meek and Morton, (2016) who demonstrated that the ulcerative colitis is an inflammatory reaction disease that associated with mobilization and recruitment some types of white blood cells (WBCs) such as lymphocytes, neutrophils, and macrophages from the circulation to the colon mucosa. Meanwhile, monocytes showed significant increase after 2 days, and significant decrease in lymphocytes/monocytes ratio (L/MR) in acetic acid-treated group after 2 and 4 days when compared with control. The obtained results are in agreement with Chen et al., (2017) who found that elevated

monocyte counts and decreased lymphocytes to monocytes ratio (L/MR) values were significantly differed between active UC and UC in remission and performed better than other leukocyte profiles. Regarding to TLC showed significant increase in hesperidin protected plus acetic acid after 2 days when compared with acetic acid-treated group. Additionally, significant increases lymphocytes and L/MR was observed in hesperidin protected plus acetic acid-treated group after 2 and 4 days when compared with acetic acid-treated group. Our results agree with Camps-Bossacoma et al., (2017) who reported that hesperidin does possess immunoregulatory properties in intestinal immune response. Hesperidin administration changed mesenteric lymph node lymphocyte (MLNL) composition in the intestinal epithelium (TCR + cells). Lymphocytes represented primarily by the  $TCR\gamma\delta+$  T cells, provide signals that enhance barrier function and intercalate between intestinal epithelial cells on the basolateral side of epithelial tight junctions (Dalton et al., 2006). Meanwhile, there were significant decreases in neutrophils, and N/LR in hesperidin monocytes,

protected plus acetic acid-treated group after 2 and 4 days when compared with acetic acid-treated group. Our results agreed with Ohtsuki et al., (2002) who explained hesperidin have anti-iflammatory properities. Our result is confirmed by histopathological examination of colon tissue which revealed marked decrease inflammatory cells infiltration on the 4<sup>th</sup> days of colitis. Concerning to biochemical parametars in acetic acid-treated group, alkaline phosphatase (ALP) results revealed significant elevations after 2 and 4 days when compared with control group. These results agree with that observed by Kumar et al., (2014) who reported that Colonic inflammation was additionally portrayed by an increase in ALP level, which has been principally leucocyte. attributed to Meanwhile, a significant decrease in TP was observed in acetic acid treated group after 4 days when compared with control group. Significant decreases in albumin and A/GR was observed in acetic acid-treated group after 2 and 4 days when compared with control group with significant increase in globulin of acetic acid treated group was observed after 2 and4 days when compared with control group. Our results agree with Ungaro et al., (2012). Abnormal integrity of intestinal wall in colitis consequently defected in the adsorptive function of the intestine leading to malabsorbance of protein and fats with anorexia (malnutrition of protein and fat) which caused decrease of protein and lipid synthesis in liver and weight loss during the first periods of experiment (Minaiyan et al., 2015). Decrease of total proteins and albumin in colitis groups could be caused by the direct effects of acetic acid on intestinal wall integrity and oxidative stress induction (Wang et al., 2016). A/G ratios decrease due globulin levels rising during inflammation (Suh et al., 2014). Globulin family has several members including alpha, beta, and gamma globulins. Among them, gamma globulin accounts for the largest proportion. It is known immunoglobulin or antibody and secreted

by B cells of the adaptive immune system. Therefore, it plays an important role in immunity. An increased level of globulin has been proved to be related to inflammation (Gabay and Kushner, 1999; Wang et al., 2016).

Regarding to Hesperidin protected plus acetic acid treated rats; significant reduction in ALP was observed after 2 and 4 days when compared with acetic acid-treated group. Meanwhile, significant elevations were observed in TP, albumin, and A/GR after 2 and 4 days in hesperidin protected plus acetic acid-treated with significant decrease in globulin in hesperidin protected plus acetic acid treated group after 2 days when compared with acetic acid-treated group. These results agree with Li and Schluesener, (2017) who explained that the therapeutic activity of hesperidin in several pathological conditions that might be attributed to the anti-inflammatory and antioxidant effects of these constituents. Additionally, Hesperidin improves the colonic absorptive function greatly compromised in experimental colitis, leading to fewer diarrhea symptoms, which are frequent in intestinal inflammation (Crespo, et al., 1999).

Concerning to cytokines, IL-1ß in acetic acid-treated group observed significant upregulation gene expression level in colon tissue after 4 days when compared with control group. Our results agree with Al-Rejaie et al., (2013). An excess of free radicals leads to the impairment of the local intestinal mucosal barrier, and immune activation causes a transient production of inflammatory cytokines IL-1 contributing to the inflammatory process of ulcerative colitis (Pravda, 2005). Meanwhile, no significant change in IL-10 gene expression level in colon tissue of acetic acid was observed after 4 days when compared with control group. These results agree with Togawa, (2002) who showed no significant change in IL-10 in colitis and disagree with Tomoyose et al., (1998); Barada, (2007) who reported that a rise of IL-10 was observed in colitis. Meanwhil, Ishizuka et

al., (2001)reported that decreased production of IL-10 was associated with severe cases of IBD. IL-10 defciency leads spontaneous colitis (Huber, 2011; Rubtsov, 2008). Polymorphisms in the genes that encode IL-10 or IL-10 receptor are linked to increased incidence of IBD (Rubtsov. 2008: Franke. 2008). significant up-regulation gene expression level in colon tissue in iNOs of acetic acidtreated group was observed after 4 days when compared with control group. Our results agree with Piechota-Polanczyk and (2014).**INOS-derived** Fichna, stimulates TNF- production in the middle and distal colon, which promotes the infiltration of neutrophils for example through stimulation of synthesis intracellular adhesion molecule (ICAM) and P-selectin, therefore leading to colonic tissue damage (Yasukawa et al., 2012).

Regarding to COX-2, significant upregulation gene expression level in colon tissue was observed in acetic acid-treated group after 4 days when compared with control group. These results agree with Tsubouchi et al., (2006). There is two isoforms of COX: constitutive COX-1 and inducible COX-2. COX-1 has been considered crucial for mucosal integrity since it produces cytoprotective and antiinflammatory prostaglandins such as PGE2 (Dubois et al., 1998). On the contrary, the expression of COX-2 can be induced by a variety of stimuli related inflammatory response. This isoform is responsible for an increased production of prostaglandins involved in IBD (Morita, 2002; Willoughby and Moore, 2000).

Concerning to ZO-1 in acetic acid-treated group a significant up-regulation gene expression level in colon tissue was observed after 4 days when compared with control group. These results agree with Xavier and podolsky, (2007) who exhibit a dysfunctional intestinal epithelium barrier with increased tight junction permeability was occurred in genetically predisposed IBD. The release of TNF- and INF-induces intestinal damage in IBD, such as

changes in tight junction (TJ) structures, apoptosis and enhanced bacterial translocation (Hering et al., 2012), that can be reproduced in cell and animal experimental models.

In addition, several studies suggest that the impairment of the epithelial barrier function can be considered as one of the early events that occur in intestinal inflammation, since it facilitates the entry of antigens from the intestinal lumen to the mucosa that may prompt the uncontrolled and exacerbated immune response (Vivinus-Nebot et al., 2014).

Concerning to IL-1B, INOs, COX-2, and ZO-1, they showed significant decrease in hesperidin protected plus acetic acid-treated group when compared with acetic acid group. These results agree with Shin et al., (2009); Bruckner et al., (2012); Camuesco et al., (2004); Ren et al., (2015); Kwon et al., (2005); Dou et al., (2013). One preliminary study reported that hesperidin presents antioxidant and antiinflammatory properties (Sezer et 2011). Hesperetin, derived from hydrolysis of the aglycone, and hesperidin have previously been reported to be capable of scavenging peroxynitrite (ONOO-) (Kim diphenyl-2-2004), 1. 1al.. picrylhydrazyl (DPPH) radical and reactive oxygen species (ROS) (Jung et al., 2003), so it has been suggested that hesperetin promotes cellular defence activation in the protection against ONOO--involved diseases, such as inflammatory conditions (Kim et al., 2004).

inhibition of COX-II gene The bv hesperidin have blocked may production of prostaglandins leading to the suppression of inflammatory response. The NF B arouses proinflammatory pathway by stimulating the expression of various inflammatory cytokines, chemokines and molecules adhesion (Lawrence, 2009). Therefore, inhibition of NF- B by hesperidin may have blocked the NF- Binflammatory pathway induced subsequently invoked anti-inflammatory action (Ghorbani et al., 2012). In addition, The Northern blot assay showed that the LPS-induced gene expression of COX-2 was clearly inhibited by hesperetin and hesperidin at a concentration of 250 lM, suggesting that these compounds possess an anti-inflammatory effect (Murakami et al., 2005).

### 5. CONCLUSION

In conclusion, the results of present study revealed that ulcerative colitis induced by acetic acid as well as protection and treatment with hesperidin in ulcerative colitis could be reflected by alterations in biochemical parameters and proinflammatory cytokines, indicating the anti-inflammatory and antioxidant properties of hesperidin extract as powerful agents in ulcerative colitis.

### 6. REFERENCES

- Acipayam, C., Bayram, I., Daglioglu, K., Doran, F., Yilmaz, S., Sezgin. G., Totan-Ates, B., Ozkan, A., and Tanyeli, A., (2013): The Protective Effect of Hesperidin on Methotrexate-Induced Intestinal Epithelial Damage in Rats: An Experimental Study.
- Al-Rejaie, S.S., Abuohashish, H.M., Al-Enazi, M.M., Al-Assaf, A.H., Parmar, M.Y., and Ahmed, M.M., (2013): Protective effect of naringenin on acetic acid-induced ulcerative colitis in rats. *World J. Gastroenterol.* 19, 5633–5644.
- Banchroft, J.D., Stevens, A., and Turner, D.R., (1996): 4<sup>th</sup> Ed. Churchil Livingstone, New York, London, San Francisco, Tokyo.
- Barada, K. A., (2007): Up-regulation of nerve growth factor and interleukin-10 in inflamed and non-inflamed intestinal segments in rats with experimental colitis. *Cytokine* 37, 236–245.
- Beisner, J., Stange, ED., and Wehkamp, J., (2010): Innate antimicrobialimmunity in inflammatory bowel diseases.

- Expert Rev ClinImmunol 6(5):809–818.
- Bruckner, M., Westphal, S., Domschke, W., Kucharzik, T., and Lugering, A., (2012): Green tea polyphenol epigallocatechin-3- gallate shows therapeutic antioxidative effects in amurine model of colitis.
- Camps-Bossacoma, M., Franch, A., Pérez-Cano, F., and Castell, M., (2017): Influence of Hesperidin on the Systemic and Intestinal Rat Immune Response. Nutrition and Food Safety Research Institute (INSA-UB) *Nutrients*, 9, 580; doi:10.3390/nu9060580.
- Camuesco, D., Comalada, M., Rodriguez-Cabezas, M.E., Nieto, A., Lorente, M.D., Concha, A., Zarzuelo, A., and Galvez, J., (2004): The intestinal anti-inflammatory effect of quercitin is associated with an inhibition in iNOS expression. *Br. J. Pharmacol.* 143, 908-918.
- Chen, N., Li, W., and Huang, K., (2017):

  "Increased plateletlymphocyte ratio closely relates to inferior clinical features and worse long-term survival in both resected and metastatic colorectal cancer: an updated systematic review and metaanalysis of 24 studies,"

  Oncotarget, vol. 8, pp. 32356–32369.
- Cherfane, C. E., Gessel, L., Cirillo, D., Zimmerman, M.B., and Polyak, S., (2015): "Monocytosis and a low lymphocyte to monocyte ratio are effective biomarkers of ulcerative colitis disease activity," Inflammatory Bowel Diseases, vol. 21, pp. 1769–1775.
- Crespo, M.E., Galvez, J., Cruz, T., Ocete, M.A., and Zarzuelo, A., (1999): Antiinflammatory activity of diosmin and hesperidin in rat colitis induced by TNBS. Planta Med. 65:651–653
- Dalton, J. E., Cruickshank, S. M., and Egan, C. E., (2006): "Intraepithelial

- gammadelta+ lymphocytes maintain the integrity of intestinal epithelial tight junctions in response to infection," *Gastroenterology*, vol. 131, no. 3, pp. 818–829.
- Debnath, T., Hasnat, M.A., Pervin, M., Lee, S.Y., Park, S.R., Kim, D.H., Kweon, H.J., Kim, J.M., and Lim, B.O., (2012): Chaga mushroom (*Inonotus obliquus*) grown on germinated brown ricesuppresses inflammation associated with colitis in mice. *Food Sci. Biotechnol.21*, 1235-1241.
- Dou, W., Zhang, J., Sun, A., Zhang, E., Ding, L., Mukherjee, S., Wei, X., Chou, G., Wang, Z.T., and Mani, S., (2013): Protective effect of naringenin against experimental colitis via suppression of Toll-like receptor 4/NF- B signalling. *Br J Nutr* 110: 599-608.
- Doumas, BT., Watson, W.A., and Biggs, H.G., (1971): Albumin standards and the measurement of serum albumin with bromcresol green. Clin Chim Acta, 31(1): 87-96.
- Dubois, R.N., Abramson, S.B., Crofford, L., Gupta, R.A., Simon, L.S., Van De Putte, L.B., and Lipsky, P.E., (1998): Cyclooxygenase in biology and disease. *FASEB J.*, 12, 1063–1073.
- Ellrichmann, M., Wietzke-Braun, P., Dhar, S., Nikolaus, S., Arlt, A., Bethge, J., Kuehbacher, T., Wintermeyer, L., Balschun, K., Klapper, W., Schreiber, S., and Fritscher-Ravens, A., (2014): Endoscopic ultrasound of the colon for the differentiation of Crohn'sdisease and ulcerative colitis in comparison with healthycontrols. *Aliment Pharmacol Ther*.39:823-833.
- Franke, A., (2008): Sequence variants in IL10, ARPC2 and multiple other loci contribute to ulcerative colitis

- susceptibility. *Nat. genet.* 40, 1319–1323.
- Gabay, C., and Kushner, I., (1999): Acutephase proteins and other systemic responses to inflammation. N Engl J Med. 340(6):448-54.
- Ghorbani, A., Nazari, M., Jeddi-Tehrani, M., and Zand, H., (2012): The citrus flavonoid hesperidin induces p53 and inhibits NF- B activation in order to trigger apoptosis in NALM-6 cells: involvement of PPAR -dependent mechanism. Eur J Nutr 51: 39-46.
- Hering, NA., Fromm., M., and Schalzke, JD., (2012): Determinants colonic barrier function in inflammatory bowel disease and potential therapeutics . Department of Gastroenterology, Division of Nutritional Medicine and Institute of Clinical Physiology, Charit'e, Benjamin Campus Franklin. Berlin, Germany. J Physiol 590.5 pp 1035-1044.
- Hering, NA., Fromm., M., and Schalzke, JD., (2012): Determinants colonic barrier function in inflammatory bowel disease and potential therapeutics . Department of Gastroenterology, Division of Nutritional Medicine and Institute of Clinical Physiology, Charit'e, **Campus** Benjamin Franklin, Berlin, Germany. J Physiol 590.5 pp 1035-1044.
- Huber, S., (2011): T17 cells express interleukin-10 receptor and are controlled by Foxp3 (–) and Foxp3+ regulatory CD4+ T cells in an interleukin-10-dependent manner. *Immunity* 34, 554–565.
- Ishizuka, K., Sugimura, K., Homma, T., Matsuzawa, J., and Mochizuki, T., (2001); Influence of interleukin-10 on the interleukin-1 receptor antagonist/interleukin-1 ratio in the colonic mucosa of ulcerative colitis, Digestion 63(S1), 22--27.

- Jung, H.A., Jung, M.J., Kim, J.Y., Chung, H.Y., and Choi, J.S., (2003): Inhibitory activity of flavonoids from *Prunus davidiana* and other flavonoids on total ROS and hydroxy radical generation. Arch Pharm Res 26: 809-815.
- Khor, B., Gardet, A., and Xavier, R.J., (2011): "Genetics and pathogenesis of inflammatory bowel disease," *Nature*, vol. 474, no. 7351, pp. 307–317.
- Kim, J.Y., Jung, K.J., Choi, J.S., and Chung, H.Y., (2004): Hesperetin: potent antioxidant against peroxynitrite. Free Radic Res *38*: 761-769.
- Kinnear, P., and Gray, C., (2006): SPSS 12 made simple. Psychology press.
- Konturek, P.C., Brzozowski, T., and Engel, M., (2009): Ghrelin ameliorates colonic inflammation. Role of nitric oxide and sensory nerves. J Physiol Pharmacol 60: 41-47.
- Kumar, V.S., Rajmane, A.R., Adil, M., Kandhare, A.d., Ghosh, P., and Bodhankar, S.L., (2014): Naringin ameliorates acetic acid induced colitis through modulation of endogenous oxido-nitrosative balance and DNA damage in rats. *J Biomed Res* 28: 132-145 [PMId: 24683411]
- Kwon, K. H., Murakami, A., Tanaka, T., and Ohigashi, H., (2005): Dietary rutin, but not its aglycone quercetin, ameliorates dextran sulfate sodium- induced experimental colitis in mice: Attenuation of pro- inflammatory gene expression. *Biochem. Pharmacol.* 69, 395–406.
- Lawrence, T., (2009): The Nuclear Factor NF- B Pathway in Inflammation. Cold Spring Harb Perspect Biol 1: a001651.
- Li, C., and Schluesener, H., (2017): Healthpromoting effects of the citrus

- flavanone hesperidin. Crit Rev Food Sci Nutr 57: 613-631.
- Livak, K.J., and Schmittgen, T.D., (2001):

  Analysis of relative gene expression data using real-time quantitative PCR and the 2(-Delta Delta C(T)) Method. Methods 25:402–408.
- Meek, T.H., and Morton, G.J., (2016): The role of leptin in diabetes: metabolic effects Diabetologia. 59(5): 928-932.
- Minaiyan, M., Hajhashemi, V., Rabbani, M., Fattahian, E., and Mahzouni, P., (2015): Effect of venlafaxine on experimental colitis in normal and reserpinised depressed rats. Res. Pharm. Sci. 10(4): 295–306.
- Mohsen, M., Alireza, G., and Parvin, M., (2011): Comparative study of *Berberis vulgaris* fruit extract and berberine chloride effects on acetic acid induced colitis in rats. Iran J Pharm Res 10:97–104.
- Morita, I., (2002): Distinct functions of cox-1 and cox-2. *Prostaglandins Other Lipid Mediat.* 68–69, 165–175.
- Mousavizadeh, K., Rahimian, R., Fakhfouri, G., Aslani, F.S., and Ghafourifar, P., (2009): Anti-inflammatory effects of 5-HT receptor an tagonist, tropisetron on experimental colitis in rats. *Eur J ClinInvest* 39: 375-383.
- Murakami, Y., Shoji, M., Hirata, A., Tanaka, S., Yokoe, I., and Fujisawa, S., (2005): Dehydrodiisoeugenol, an isoeugenol dimer. inhibits lipopolysaccharide-stimulated nuclear factor kappa B activation and cyclooxygenase-2-expression in macrophages. Arch Biochem Biophys 434: 326-332.
- Ohtsuki, K., Abe, A., Mitsuzuwi, H., Kondo, M., Uemura, K., Iwasaki, Y., and Kondo, Y., (2002): Effects of long-term administration of hesperidin and glucosyl hesperidin to spontaneo usly hypertensive

- rats. J Nutr Sci Vitaminol (Tokyo) 48:420–422
- Parhiz, H., Roohbakhsh, A., Soltani, F., Rezaee, R., and Iranshahi, M., (2015): Antioxidant and anti-inflammatory properties of the Citrus flavonoids hesperidin and hesperetin: An updated review of their molecular mechanisms and experimental models. Phytother. Res.29, 323–331.
- Piechota-Polanczyk A., and Fichna, J., (2014): Review article: the role of oxidative stress in pathogenesis and treatment of inflammatory bowel diseases. Naunyn Schmiedebergs Arch Pharmacol 387:605–620.
- Pravda, J., (2005): Radical Induction Theory of ulcerative colitis. World J Gastroenterol 11: 2371–2384.
- Rachmilewitz D, Karmeli F, and Okon E. (1995): Experimental colitis is ameliorated by inhibition of nitric oxide synthase activity. Gut 37: 247-255.
- Rahimi, R., Shams-Ardekani, MR., and Abdollahi, M., (2010): A review of the efficacy of traditional Iranian medicine for inflammatory bowel disease World J Gastroenterol. 16:4504–14.
- Ren, G., Sun, A., Deng, C., Zhang, J., Wu, X., Wei, X., Mani, S., Dou, W., and Wang, Z., (2015): The anti-inflammatory effect and potential mechanism of cardamonin in dss-induced colitis. *Am. J. Physiol. Gastrointest. Liver Physiol.* 309, *G517-G527*.
- Rubtsov, Y. P., (2008): Regulatory T cell-derived interleukin-10 limits infammation at environmental interfaces. *Immunity* 28, 546–558.
- Sezer, A., Usta, U., Kocak, Z., and Yagci, M.A., (2011): The effect of aflavonoid fractions diosmin? Hesperidin on radiation-induced acute proctitis in a rat model. J. Cancer Res. Ther. 7, 152–156.

- Shin, E.K., Kwon, H.S., Kim, Y.H., Shin, H.K., and Kim, J.K., (2009): Chrysin, a natural flavone, improves murine inflammatory bowel diseases. *Biochem. Biophys. Res. Commun.* 381, 502–507.
- Stecher, B., and Hardt, W.D., (2008): The role of microbiota in infectious disease. Trends Microbiol16:107–14.
- Suh, B., Park, S., Shin, D.W., Yun, J.M., Keam, B., Yang, H.K., Ahn, E., Lee, H., Park, J.H., and Cho, B., (2014): Low albumin-to-globulin ratio associated with cancer incidence and mortality in generally healthy adults. Ann Oncol. 25(11):2260–6.
- Tietz, N.W., Burtis, C.A., Duncan, P., and Ervin, K., (1983): Reference method for measurement of alkaline phosphatase activity in human serm. Journal of clinical chemistry, 29 (5): 751-761.
- Togawa, J., (2002): Lactoferrin reduces colitis in rats via modulation of the immune system and correction of cytokine imbalance *Am.J. Physiol. Gastrointest Liver Physiol* 283, G187–G195.
- Tomoyose, M., Mitsuyama, K., Ishida, H., Toyonaga, A., and Tanikawa, K., (1998): Role of interleukin-10 in a murine model of dextran sulfate sodium-induced colitis. *Scand. J. Gastroenterol.* 33, 435–440.
- Tsubouchi, R., Hayashi, S, Aoi, Y, Nishio, H, Terashima, S, Kato, S., and Takeuchi, K; (2006): Healing impairment effect of cyclooxygenase inhibitors on dextran sulfate sodium-induced colitis in rats 91-100.
- Ungaro, R., Babyatsky, M.W., Zhu, H., and Freed, J S., (2012): Protein-losing enteropathy in ulcerative colitis. Case Rep. Gastroenterol 6(1): 177–182.
- Vassault, A., Grafmeyer, D., Naudin, C., Dumont, G., Bailly, M., Henny, J., Gerhardt, M., and Georges, P.,

- (1986): Protocole de validation de techniques *Ann Biol Clin 44-45*.
- Frin-Mathy, Vivinus-Nebot, M., G., Н., Dainese, Bzioueche, Bernard, G., Anty, R., Filippi, J., Saint-Paul, M.C., Tulic, M.K., and Verhasselt, V., (2014): Functional bowel symptoms in quiescent inflammatory bowel diseases: Role epithelial barrier of disruption and low-grade inflammation. Gut 63, 744-752.
- Wang, H., Xu, H., Qu, L., Wang, X., Wu, R., and Gao, X., (2016): Red blood cell distribution width and globulin, noninvasive indicators of fibrosis and inflammation in chronic hepatitis patients. Eur J Gastroenterol Hepatol 28(9):997-1002.
- Willoughby, D.A., and Moore, A.R., (2000): Colville-Nash, P.R. Cox-

- 1, cox-2, and cox-3 and the future treatment of chronic inflammatory disease. *Lancet 355*, 646–648.
- Xavier, R.J., and Podolsky, D.K., (2007): Unravelling the pathogenesis of inflammatory boweldisease. Nature 448:427–34.
- Xue, T.C., Zhang, L., Xie, X.Y., Ge, N.L., Li, L.X., and Zhang, B.H., (2014): Prognostic significance of the neutrophil-to-lymphocyte ratio in primary liver cancer: a meta-analysis. PLoS One 9: 96072.
- Yasukawa, K., Tokuda, H., Tun, X., Utsumi, H., and Yamada, K., (2012): The detrimental effect of nitric oxide on tissue is associated with inflammatory events in the vascular endothelium and neutrophils in mice with dextran sodium sulfate-induced colitis. Free Radic Res 46:1427–1436.